Introducing the left coronary artery

Additional useful views

Lateral view



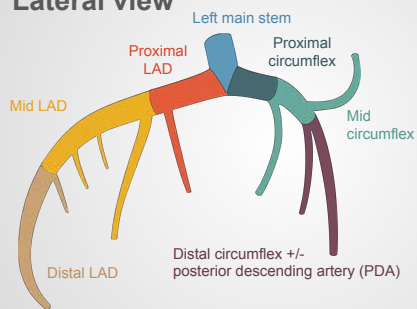

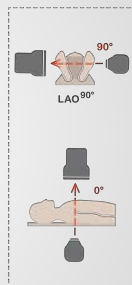

PA Cranial view



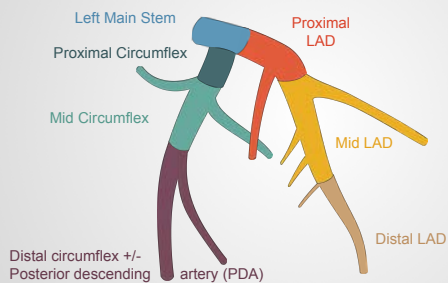

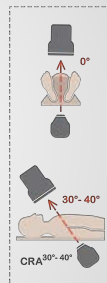

PA Caudal view

